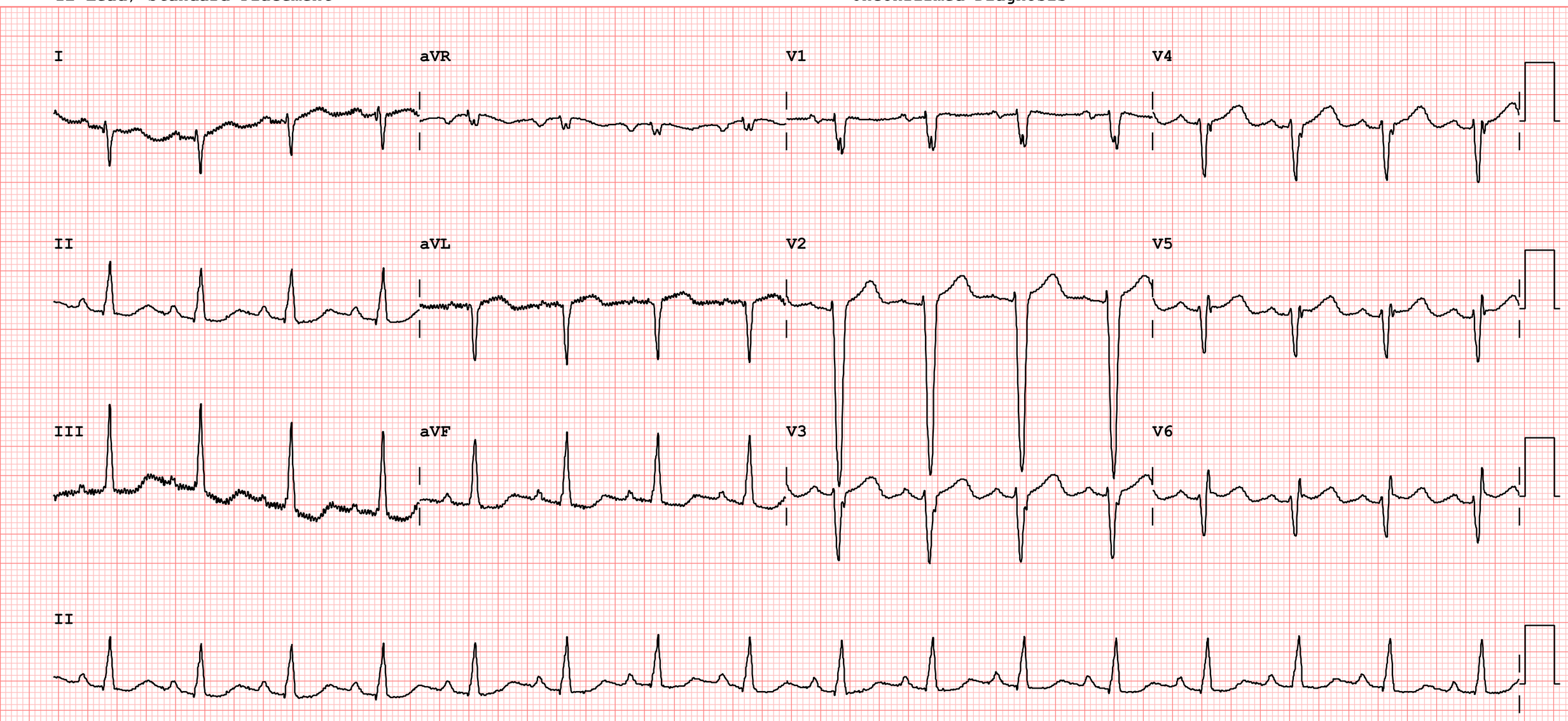
KANDIKONDA SREEJA 01/04/2022 10:43:13

14 Years Female SRINIVASA HEART CENTRE,HNK,WGL.

Rate	96	. ---------- PEDIATRIC ECG INTERPRETATION ----------
RR	625	. ATRIAL FIBRILLATION.....V-rate 96- 97, irreg A-activity
PR		. CONSIDER RIGHT VENTRICULAR HYPERTROPHY.....R/S <0.90 in V6
QRSD	110	. BORDERLINE PROLONGED QT INTERVAL.....QTc >475mS
QT	383	
QTcB	484	
QTcF	448	
--AXIS--		
P		
QRS	106	- ABNORMAL ECG -
T	-24	

12 Lead; Standard Placement Unconfirmed Diagnosis



Device: Speed: 25 mm/sec Limb: 10 mm/mV Chest: 10.0 mm/mV F 60~ 0.15-150 Hz 100B CL P?